

# Malignant Potential of Endobronchial Glomangioma: A Case Report of an Unpredictable Diagnosis and Unexpected Outcome



Ginanjar Arum Desianti<sup>1,\*</sup> , I Wayan Pande Adhyaksa<sup>2</sup> , Eylin Halim Rahardjo<sup>3</sup> and Agung Wibawanto<sup>3</sup>

<sup>1</sup>University of Indonesia, Department of Pulmonology and Respiratory Medicine, Faculty of Medicine, Universitas Indonesia - Persahabatan National Respiratory Referral Hospital, Jakarta, Indonesia

<sup>2</sup>University of Indonesia, Department of Pulmonology and Respiratory Medicine, Faculty of Medicine, Universitas Indonesia, Jakarta, Indonesia

<sup>3</sup>Persahabatan National Respiratory Referral Hospital, department of cardiovascular and thoracic surgery, Jakarta, Indonesia

## Abstract:

**Background:** Glomus tumors are neoplasms typically arising from the glomus body in the skin or subcutaneous tissue. They are rarely found in visceral organs, including the respiratory tract. Glomangioma is a vascular variant, and its pulmonary subtype is challenging to predict due to the absence of specific symptoms or distinctive radiological features. While most glomangiomas are benign, in rare cases, they can exhibit aggressive clinical and histological characteristics, leading to severe conditions.

**Case presentation:** We report a case of malignant endobronchial glomangioma in a patient presenting with hemoptysis and atypical chest pain. Chest computed tomography (CT) revealed an endobronchial tumor in the left distal main stem bronchus, partially obstructing the lumen. The patient was clinically diagnosed with suspected metastatic lung cancer and was scheduled for bronchoscopy and biopsy. During the biopsy, a rounded, bulging mass was partially removed; however, significant intraoperative bleeding occurred, necessitating the formation of an intentional blood clot. Ongoing bleeding and airway necessitated emergency pneumonectomy after 24 hours. Unfortunately, the patient experienced cardiac arrest postoperatively and died. Pathological examination revealed a mass with prominent vascular components lined by endothelial cells, with immunohistochemistry showing positivity only for smooth muscle actin, supporting the diagnosis of glomangioma.

**Conclusion:** Although difficult to diagnose clinically prior to biopsy, malignant endobronchial glomangioma should be considered in certain patient populations due to its specific outcomes and complications. Preventive measures and targeted interventions should be implemented to manage iatrogenic bleeding complications associated with biopsy procedures.

**Keywords:** Endobronchial, Lung, Glomus tumor, Glomangioma, Malignant, Outcome.

© 2025 The Author(s). Published by Bentham Open.

This is an open access article distributed under the terms of the Creative Commons Attribution 4.0 International Public License (CC-BY 4.0), a copy of which is available at: <https://creativecommons.org/licenses/by/4.0/legalcode>. This license permits unrestricted use, distribution, and reproduction in any medium, provided the original author and source are credited.

\*Address correspondence to this author at the Department of Pulmonology and Respiratory Medicine, Faculty of Medicine, University of Indonesia - Persahabatan Hospital, Jl Persahabatan Raya No.1, Jakarta, Indonesia 13230, Tel: +628161333070, E-mail: [arum.ginanjar@gmail.com](mailto:arum.ginanjar@gmail.com)

Cite as: Desianti G, Adhyaksa I, Rahardjo E, Wibawanto A. Malignant Potential of Endobronchial Glomangioma: A Case Report of an Unpredictable Diagnosis and Unexpected Outcome. Open Respir Med J, 2025; 19: e18743064397717. <http://dx.doi.org/10.2174/0118743064397717250715093022>



CrossMark

Received: March 16, 2025

Revised: June 19, 2025

Accepted: June 25, 2025

Published: July 23, 2025



Send Orders for Reprints to  
[reprints@benthamscience.net](mailto:reprints@benthamscience.net)

## 1. INTRODUCTION

Glomus tumor is a predominantly benign neoplasm originating from the glomus body, which is part of the thermoregulation pathway in the dermis [1]. It is rarely found as an extracutaneous tumor and is commonly found in the upper extremities [2]. There are several case reports that have documented extracutaneous glomus tumors in the trachea and lungs, but the exact incidence remains unknown [3-7]. In this report, we describe a case of uncertain malignant potential of endobronchial glomangioma, presenting with hemoptysis. The diagnosis of glomangioma was unexpected, and the patient experienced severe complications and a poor outcome regarding the treatment process.

## 2. CASE REPORT

A 45-year-old male presented to the clinic with a chief complaint of occasional hemoptysis one month before admission. He also experienced chest pain and tightness, particularly in the left chest and shoulder, which worsened with physical activity. He had no other symptoms, such as shortness of breath, fever, weight loss, or hoarseness. His medical history included tuberculosis eight years ago, and he was declared cured. He had no history of hypertension, diabetes mellitus, hematological disease, and did not consume any antiplatelet or anticoagulant drugs. There was no family history of malignancy. Upon examination, his vital signs were stable, but breath sounds were diminished in the left lower lung field. There were no other physical abnormalities. He had previously undergone thoracentesis at another hospital, which yielded less

than 100 cc of exudative pleural fluid. However, no cytological or microbiological data on the pleural fluid examination were available.

His chest X-ray showed mediastinal widening with blunting of the left costophrenic angle (Fig. 1A). Chest computed tomography (CT) revealed an endobronchial tumor in the left distal main stem bronchus that partially blocked the lumen and caused lingular and lower lobe atelectasis with mild to moderate pleural effusion (Fig. 1B). The CT scan also showed multiple mediastinal and hilar lymphadenopathies at the level of 2R-L, 4R-L, 5, 6, and 9. The patient was clinically diagnosed with suspected metastatic lung cancer. He was planned to undergo bronchoscopy and biopsy as a diagnostic procedure. The hematology profile before the procedure was within normal limits.

Bronchoscopy was performed under general anesthesia using fentanyl and propofol. We identified a round, bluish, and hypervascular mass that almost completely blocked the left main stem bronchus, located approximately 4 cm from the carina (Fig. 2A). Due to the high risk of bleeding, needle aspiration and forceps biopsy were initially performed (Fig. 2B, 2C). After three biopsy attempts for each procedure, no prominent bleeding occurred, but rapid on-site evaluation (ROSE) did not provide a conclusive result. To obtain a larger sample, we planned to perform a biopsy using a 1.7 mm cryoprobe with a 5-second freezing time. The rounded and bulging mass was successfully removed, but there was significant intraoperative bleeding.



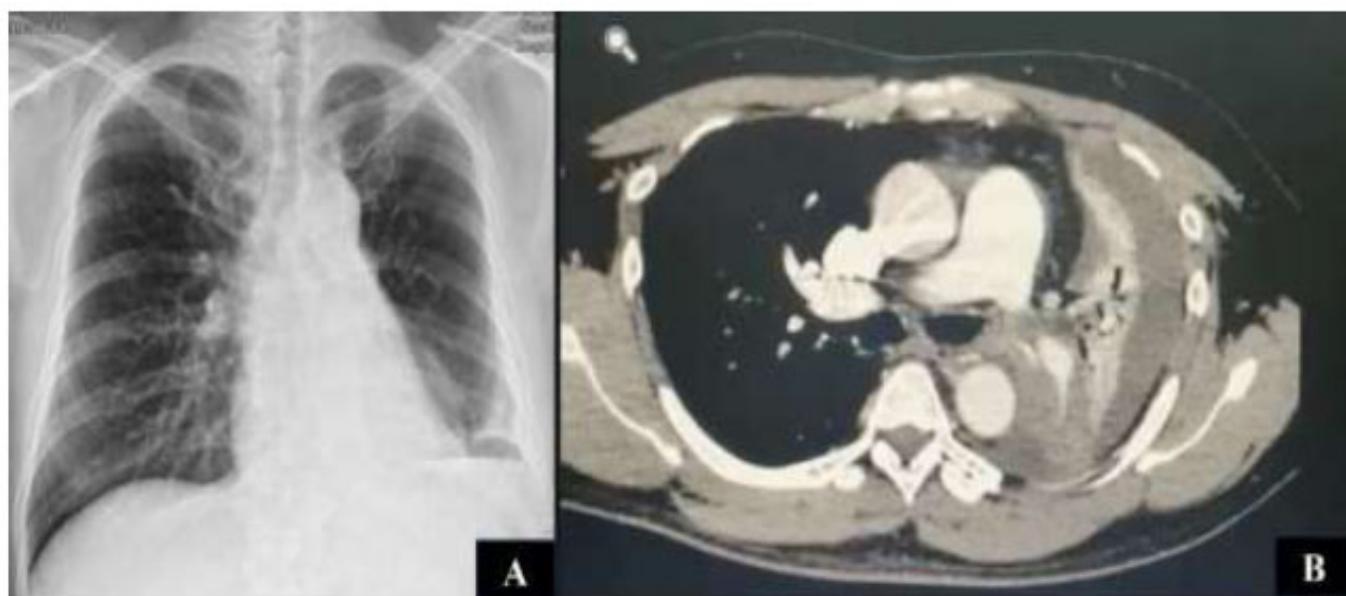

**Fig. (1).** (A) Blunting of the left costophrenic angle on chest X-ray. (B) Chest CT showed an endobronchial tumor in the left main stem bronchus, with lower lobe atelectasis and mild to moderate pleural effusion.



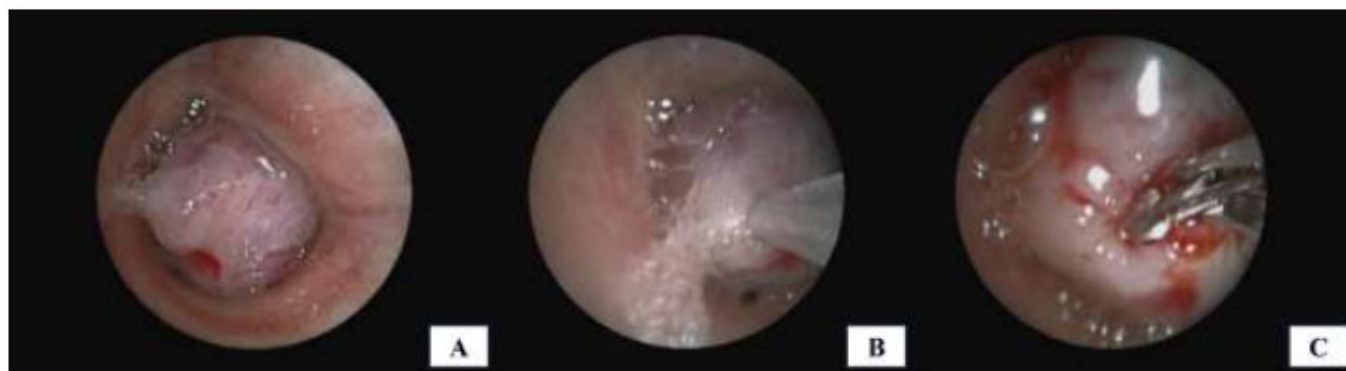

**Fig. (2).** Bronchoscopic view of the endobronchial mass: **(A)** Endobronchial mass obstructing the lumen of the left main stem bronchus; **(B)** Initial tissue sampling using a needle aspiration technique; **(C)** Rigid forceps biopsy performed on the mass surface.

Immediate hemostatic procedures were undertaken, including instillation of diluted adrenaline solution and cold saline, as well as the wedging method using a rigid scope and argon plasma coagulation (Fig. 3A). We also ensured clearance of the right lung bronchus and prevented blood flooding. Despite these interventions, the bleeding continued profusely, with a total blood loss of 200 cc. To control the bleeding, we decided to create an

intentional blood clot as a barrier at the proximal site of the bleeding source (Fig. 3B). We also used a double-lumen endotracheal tube with a bronchial blocker to secure the right airway and administered a combination of hemostatic drugs, including carbazochrome and tranexamic acid. A post-procedure chest X-ray showed total left lung atelectasis with airspace opacities in the right lower lobe (Fig. 3C).

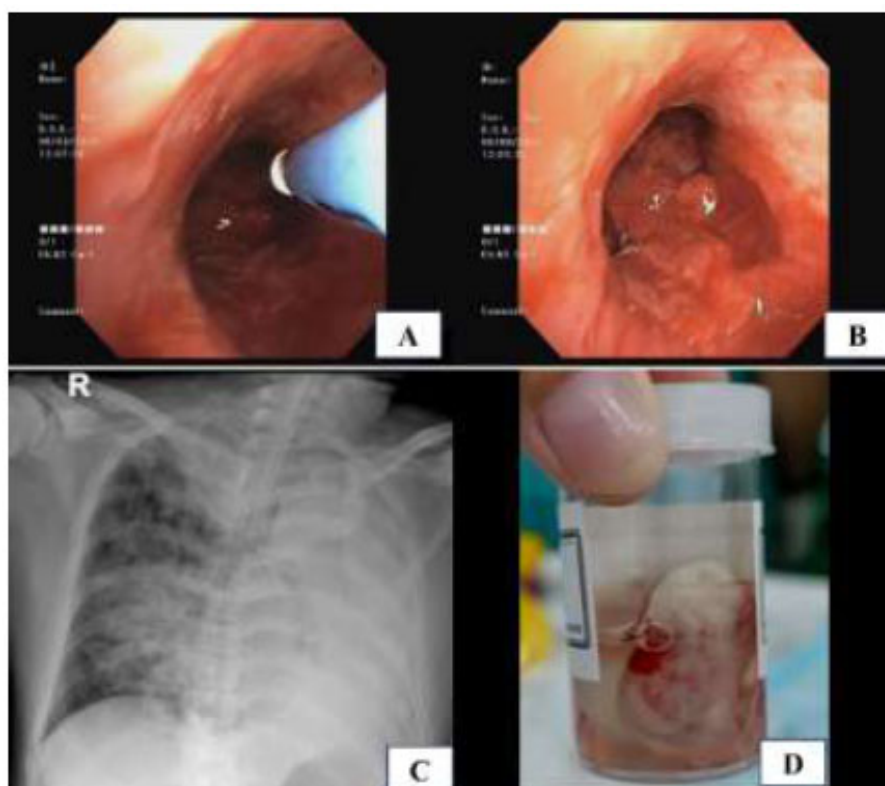

**Fig. (3).** Intraoperative and postoperative findings following bronchoscopic intervention: **(A)** Argon plasma coagulation (APC) applied to control tumor bleeding; **(B)** Intentional endobronchial blood clot for tamponade; **(C)** Post-procedure chest X-ray showing complete left lung atelectasis, right lower lobe opacities, and double-lumen endotracheal tube placement; **(D)** Gross appearance of the tumor tissue obtained using a cryoprobe biopsy.

Macroscopically, the tumor measured >2.0 cm and was located in the deep subepithelial tissue (Fig. 3D). Pathological examination showed a well-defined tumor mass consisting of proliferative blood vessels in various shapes and sizes, lined with a layer of endothelial cells. The vascular lumen was filled with erythrocytes (Fig. 4A). The tumor tissue was surrounded by respiratory epithelium, with cell proliferation observed between the vessels and within the stroma. The cells had round to oval-shaped nuclei, no nuclear atypia, were relatively monotonous, had smooth chromatin, and displayed partially clear eosinophilic cytoplasm. Further, atypical mitotic activity was difficult to identify (Fig. 4B). The stroma was generally hyalinized and partly myxoid. These characteristics were consistent with a glomus tumor

(glomangioma type), with low-grade typical carcinoid tumor as a differential diagnosis.

Immunohistochemical results showed a negative result for thyroid transcription factor 1 (TTF-1), synaptophysin (Syn), and chromogranin (CgA) (Fig. 5A-C). Those are markers for primary lung adenocarcinoma and neuroendocrine cells [8, 9]. The tumor also tested negative for cytokeratin AE1/AE3 (AE1-3) and Ki67, thus ruling out an epithelial origin and indicating a low index of proliferation (Fig. 5D, 5E). The only positive marker was smooth muscle actin (SMA) (Fig. 5F). It was concluded that the tumor was a glomangioma. Although the tumor size exceeded 2.0 cm and was in a deep site location, the absence of nuclear atypia and mitotic activity led to its classification as an uncertain malignant potential.

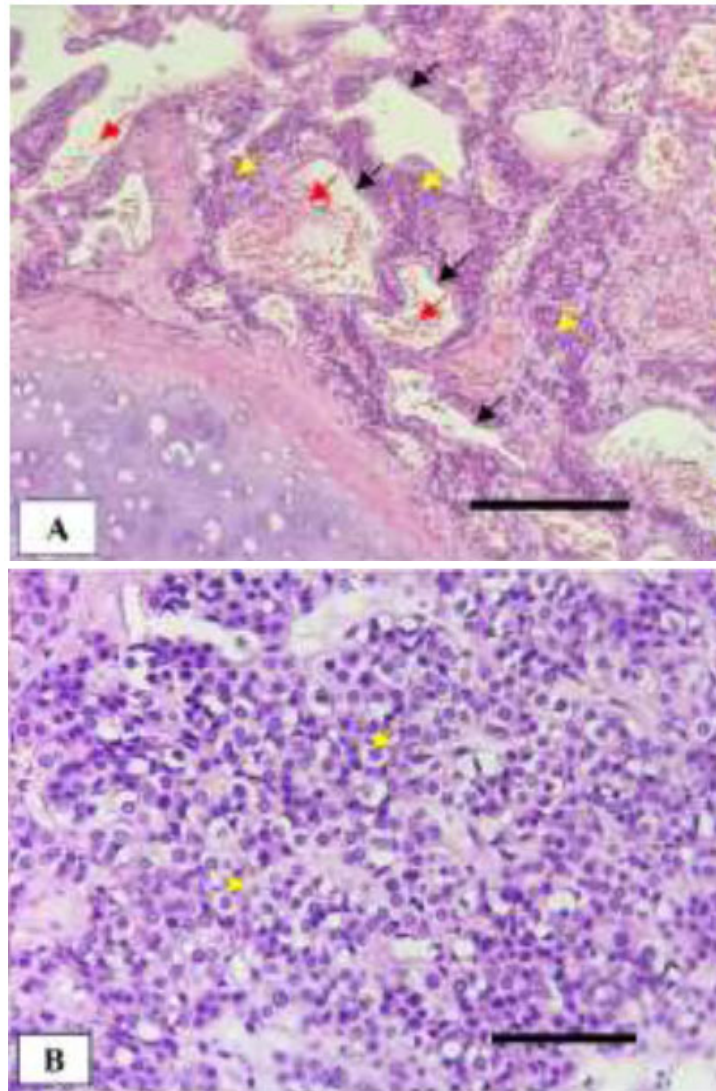

**Fig. (4).** Histopathological features of the endobronchial tumor stained with hematoxylin and eosin (H&E): **(A)** Prominent vascular components lined by endothelial cells (black arrows) and filled with erythrocytes (red arrows). Tumor cells are distributed between the vascular branches (yellow arrows) [100x magnification; scale bar: 400  $\mu$ m]; **(B)** Clusters of uniform round tumor cells with scant cytoplasm [400x magnification; scale bar: 100  $\mu$ m].

After observation for 24 hours in the intensive care unit, we planned to perform a bronchoscopy to reevaluate the bleeding. A large blood clot was found completely obstructing the left main bronchus lumen, with residual blood clot spread throughout the right main bronchus branches (Fig. 6A). This finding suggested ongoing bleeding, so we decided to perform a lung resection (Fig. 6B). Due to extensive damage, the patient underwent a left thoracotomy

pneumonectomy surgery. Mediastinal lymphadenopathies were also removed. Intraoperatively, the bronchoscopy, surgery, and anesthesia teams struggled to maintain the patient's hemodynamic stability, since the bleeding still remained and blocked airway ventilation. The procedure was completed, and the patient was admitted to the intensive care unit postoperatively. Unfortunately, 8 hours after surgery, the patient experienced cardiac arrest and died.



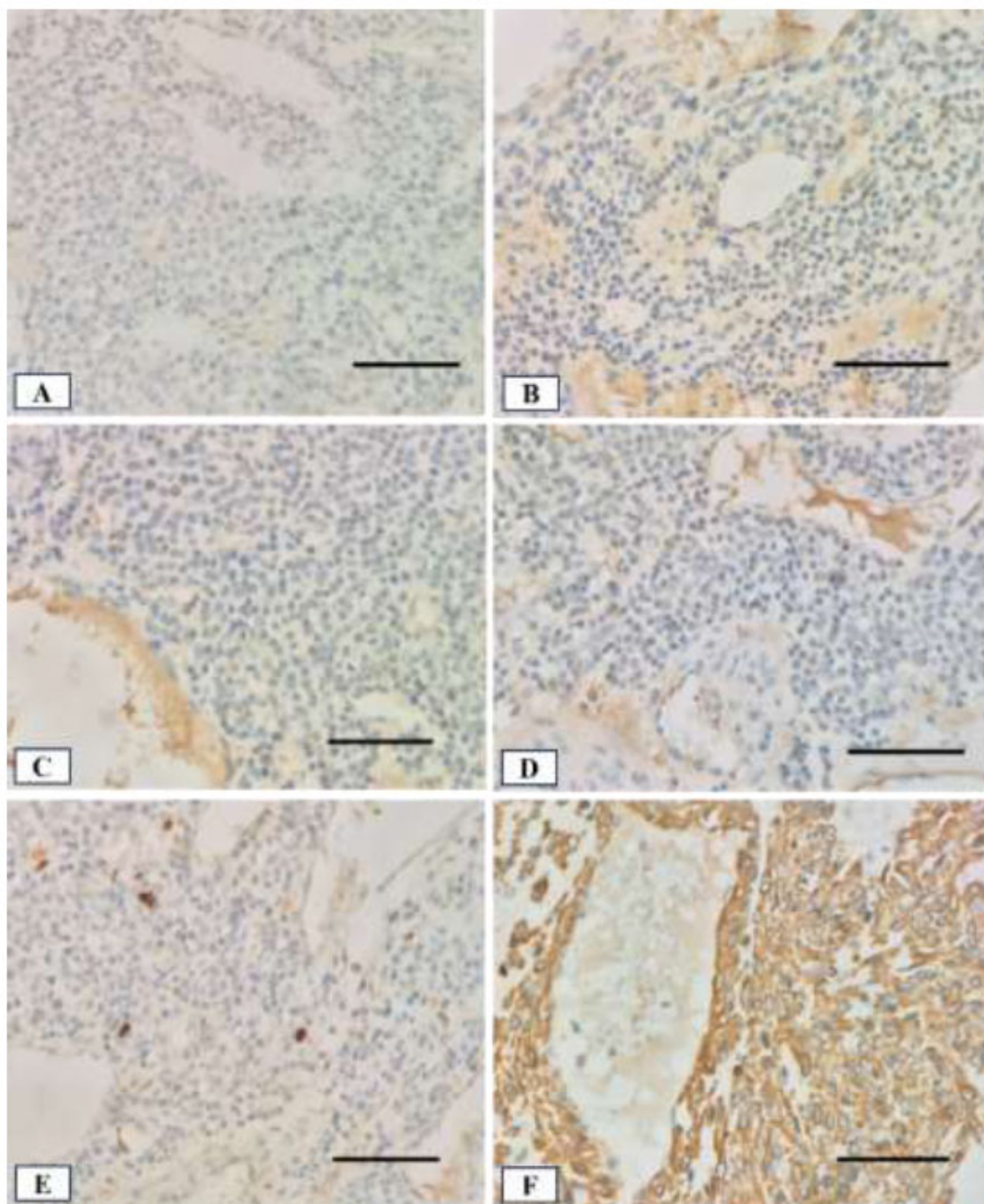

**Fig. (5).** Immunohistochemical staining of the tumor tissue with hematoxylin counterstain (400x magnification; scale bar: 100  $\mu$ m in all panels): (A) TTF-1 shows negative staining; (B) Syn and (C) CgA both show negative staining; (D) AE1-3 shows negative staining; (E) Ki-67 staining shows a low proliferative index; (F) SMA staining is strongly positive.



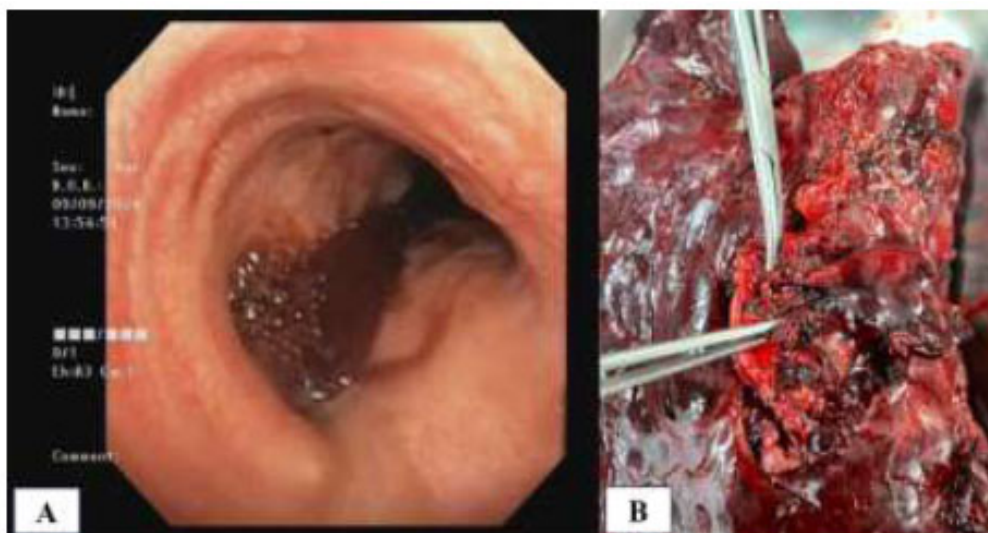

**Fig. (6).** Intraoperative findings: **(A)** Bronchoscopic view showing a large blood clot in the left main stem bronchus, with ongoing blood flow visible to the right lung; **(B)** Resected left lung specimen following thoracotomy pneumonectomy.

### 3. DISCUSSION

Glomus tumors are rare neoplasms arising from the glomus body, a structure involved in the thermoregulatory pathway, composed of glomus cells, vasculature, and smooth muscle cells [1, 2]. Histologically, they are classified into three main variants: solid glomus tumors (75%), glomangiomas (20%), and glomangiomyomas (5%) [1, 10]. Solid types have minimal vascular and smooth muscle components, glomangiomas show prominent vasculature, and glomangiomyomas feature both vasculature and spindle-shaped smooth muscle cells [1, 3]. Malignant variants are extremely rare [1].

While typically found in the digits, glomus tumors can also occur in visceral organs, including the respiratory tract [2, 10]. Primary pulmonary glomus tumors, particularly in the trachea and lung, are uncommon and usually present in individuals aged 20–40 years, with solid tumors comprising the majority (81.8%) [9]. Pulmonary glomangiomas tend to present later, around age 43–45, and show a marked male predominance (7:1), consistent with our case [11].

Our patient presented with chest pain, a common symptom of pulmonary glomus tumors, along with other possible signs, such as cough, hemoptysis, and dyspnea [6, 12–14]. Imaging showed left lung consolidation without specific features. Due to their nonspecific radiologic appearance, modalities like chest X-ray, CT, and FDG-PET have limited diagnostic value [4, 15]. Some cases may benefit from contrast enhancement due to tumor vascularity [11]. Pulmonary glomus tumors often mimic both benign and malignant endobronchial masses, commonly suspected as carcinoid tumors [6, 16]. Therefore, diagnosis is typically definitive and requires histopathologic confirmation via bronchoscopy [4, 6].

Intrabronchial characteristics vary by tumor extension, with most presenting as hypervascular masses obstructing

the airway [17, 18]. In our case, significant hemorrhage was anticipated, prompting an initial biopsy using an aspiration needle and forceps to minimize bleeding risk. However, the pathological results were inconclusive, which led us to proceed with a cryoprobe biopsy using a 5-second freeze. This resulted in mass detachment and severe bleeding. While a 3–4 second freeze is typically sufficient, longer durations are associated with larger tissue samples [19, 20]. Although Zhang *et al.* [12] recommend avoiding biopsy in hypervascular tumors, definitive diagnosis remains crucial. To control the iatrogenic bleeding, we employed vasoconstrictors (cold saline, diluted adrenaline), coagulation agents, the wedging method, and argon plasma coagulation; however, hemostasis remained difficult. Eventually, clot formation served as a barrier, preventing blood from entering the contralateral lung [21]. A double-lumen endobronchial tube with a bronchial blocker was then used to isolate and protect the unaffected lung [22].

There are three categories of glomus tumors based on the World Health Organization (WHO) classification: benign, uncertain malignant potential, and malignant [23, 24]. This classification is determined by several criteria, including tumor location, size, nuclear atypia, mitotic activity, and the presence of atypical mitotic figures Table 1 [6, 25]. Most glomus tumors are benign and occur in superficial sites [13]. In our case, the tumor met WHO criteria for uncertain malignant potential due to its size exceeding 2.0 cm and deep endobronchial location, despite lacking atypia or high mitotic activity. Histologically, the tumor was identified as a glomangioma subtype, though morphologic overlap with other pulmonary neoplasms, such as carcinoid or neuroendocrine tumors, often requires immunohistochemical (IHC) confirmation. In this patient, IHC staining showed strong positivity for smooth muscle actin (SMA) and negativity for cytokeratin AE1/AE3, Ki67,

TTF-1, synaptophysin, and chromogranin A, excluding both epithelial and neuroendocrine origins [26–28]. Notably, SMA and vimentin are recognized as hallmark markers for glomangioma diagnosis, as supported by previous reports [13, 29].

Surgical resection remains the first-line treatment for glomus tumors, especially in cases of life-threatening airway obstruction or uncontrolled hemorrhage. However, rigid bronchoscopy with debulking techniques—such as electrocautery, laser ablation, or cryotherapy—has been reported as effective in selected patients [12, 30, 31]. In patients with strong clinical suspicion, a conservative approach may help avoid surgical risks and financial burden. Nevertheless, it carries the risks of tumor rupture, progressive obstruction, or malignant transformation [12]. In our case, bronchoscopy identified and partially removed a bulging endobronchial mass. However, the procedure was complicated by severe bleeding due to the tumor's rich vascular supply. Despite multiple hemostatic efforts, the bleeding persisted. Consequently, a left thoracotomy pneumonectomy was performed after 24 hours of observation. This contrasts with the findings of Ho *et al.*, who reported successful management of glomus tumors with bronchoscopy alone [32]. Our case highlights the

limitations of endoscopic treatment in tumors that are deeply located, highly vascular, and potentially malignant. Early recognition of bleeding risk is therefore critical for guiding appropriate management.

Several studies have proposed adjunctive strategies to minimize procedural risks in hypervascular endobronchial tumors. Tanaka *et al.* demonstrated that transbronchoscopic diode laser ablation provides effective photocoagulation for bleeding-prone airway lesions, offering a minimally invasive hemostatic option [33]. Similarly, Zhou *et al.* reported that preoperative embolization in patients undergoing lung surgery for destruction significantly reduces intraoperative blood loss and operative complexity [34]. Neither modality was employed in our case, which may have contributed to the difficulty in achieving bleeding control. This highlights the importance of thorough pre-procedural planning, incorporating advanced bronchoscopic technologies and vascular management strategies to improve safety and optimize outcomes in the treatment of complex endobronchial glomus tumors. To contextualize our findings, we reviewed and summarized previous case reports of endobronchial and tracheal glomangioma as presented in Table 2.

**Table 1. WHO classification of glomus tumor [23].**

Malignant	Uncertain Malignant Potential	Benign
Nuclear atypia and any level of mitotic activity (>5 mitoses/50 high power field) or atypical mitotic figures	Not fulfilling malignant criteria. One or more atypical features other than nuclear polymorphisms, <i>e.g.</i> , size >2.0 cm and deep site location (absence of nuclear atypia)	None of the criteria for malignancy and/or malignant potential

**Table 2. Summary of Published Cases of Endobronchial and Tracheal Glomangioma.**

Author, Year	Age/Sex	Symptoms	Tumor Location	Size (cm)	Diagnostic Method	Treatment	Follow-up
Haraguchi, 1991 [35]	61/M	Asymptomatic	Mid-trachea	1.2	Bronchoscopy, biopsy	Tracheal resection	No recurrence
Shin, 1990 [36]	47/F	Cough, hemoptysis	Lower trachea	1.5×1.0×1.0	CT, bronchoscopy	Tracheal resection	No recurrence (13 mo)
Garcia-Prats, 1991 [37]	58/M	Dyspnea, cough, hemoptysis	Mid-trachea	2.5	CT, bronchoscopy	Tracheal resection	No recurrence
Arapantoni, 1995 [38]	65/M	Dyspnea, hemoptysis	Lower trachea	4.5×3	CT, bronchoscopy	Tracheal resection	No recurrence
Koskinen, 1998 [39]	66/M	Asymptomatic	Lower trachea	3×2	Bronchoscopy	Endoscopic resection + Nd-YAG	Not stated
Watanabe, 1998 [40]	43/M	Hoarseness	Lower trachea	2.0×1.6	CT, bronchoscopy	Tracheal resection	No recurrence (20 mo)
Menaissy, 2000 [41]	34/M	Hemoptysis	Mid-trachea	2.4×2.1×1.6	CT, bronchoscopy	Tracheal resection	No recurrence (4 mo)
Gowan, 2001 [42]	73/M	Cough, dyspnea, chest pain	Mid-trachea	1.6×0.6×0.3	CT, bronchoscopy	Tracheal resection	No recurrence (6 yrs)
Chien, 2003 [43]	50/F	Cough, dyspnea, hemoptysis	Lower trachea	2.5×2.5×2	CT, bronchoscopy	Tracheal resection	No recurrence (1 yr)
Nadrous, 2004 [44]	39/M	Intermittent hemoptysis	Upper trachea	2.0×1.5×1.5	CT, bronchoscopy	Tracheal resection	No recurrence (3 mo)
Haver, 2008 [45]	10/F	Dyspnea	Mid-trachea	1.8×1.3×1.3	CT, bronchoscopy	Tracheal resection	No recurrence (2 yrs)
Colaut, 2008 [46]	70/M	Dyspnea	Mid-trachea	2×1×1	CT, bronchoscopy	Endoscopic resection + Nd-YAG	No recurrence (2 yrs)



(Table 2) contd....

Author, Year	Age/Sex	Symptoms	Tumor Location	Size (cm)	Diagnostic Method	Treatment	Follow-up
Parker, 2010 [47]	43/F	Chest pain, asthma	Lower trachea	2.0×1.6×1.5	CT, bronchoscopy	Tracheal resection	Not stated
Shang, 2010 [48]	59/M	Chest pain, dyspnea	Lower trachea	2.0×1×0.5	CT, bronchoscopy	Endoscopic resection	No recurrence (12 mo)
Fukumitsu et al., 2023 [49]	34/F (pregnant)	Wheezing, dyspnea	Lower trachea	~2.1 cm	CT, bronchoscopy	Endoscopic resection	Under follow-up
Oide et al., 2016 [15]	52/M	Cough, hemoptysis	Right mainstem bronchus	1.4×1.6×2.2	CT, bronchoscopy, biopsy	Surgical resection	No recurrence
Present Case	58/M	Hemoptysis, dyspnea	Left mainstem bronchus	>2 cm	CT, bronchoscopy, biopsy (cryoprobe)	Emergency pneumonectomy	Died post-op

Footnotes: CT: Computed Tomography Nd-YAG: Neodymium-doped Yttrium Aluminum Garnet laser mo: months yrs: years Follow-up: Duration and outcome following treatment

Nonetheless, this case report has limitations. As a single case, it cannot be generalized or used to determine optimal management strategies for endobronchial glomangioma. The lack of preoperative embolization and advanced endobronchial tools, such as the diode laser, due to resource constraints, limits assessment of their potential benefits. Retrospective interpretation may also introduce observer bias.

CONCLUSION

Endobronchial glomangiomas present significant diagnostic and therapeutic challenges, particularly when located deep within the airway and exhibiting marked vascularity. Clinicians should maintain a high index of suspicion in patients with atypical endobronchial masses and hemoptysis, particularly when imaging is inconclusive. Although biopsy carries a significant bleeding risk, histopathologic confirmation is crucial. Management must be individualized and based on careful pre-procedural planning. While rigid bronchoscopy may be appropriate in selected cases, surgery remains the definitive treatment, particularly in life-threatening situations.

AUTHORS’ CONTRIBUTIONS

The authors confirm their contributions to the paper as follows: study concept and design: GAD; data collection: EHR and AW; writing of the paper: IWPA. All authors reviewed the results and approved the final version of the manuscript.

LIST OF ABBREVIATIONS

- AE1-3 = AE1/AE3
- CgA = Chromogranin A
- CT = Computed tomography
- FDG-PET = Fluorodeoxyglucose positron emission tomography
- H&E = Hematoxylin and eosin
- MSA = Muscle-specific actin
- ROSE = Rapid on-site evaluation
- SMA = Smooth muscle actin
- Syn = Synaptophysin
- TTF-1 = Thyroid transcription factor 1
- WHO = World Health Organization

ETHICS APPROVAL AND CONSENT TO PARTICIPATE

This case report was exempt from Institutional Review Board (IRB) approval as it involved a retrospective analysis, contained no identifiable patient information, and concerned a deceased individual.

HUMAN AND ANIMAL RIGHTS

Not applicable.

CONSENT FOR PUBLICATION

Written informed consent for publication of this case report and accompanying images was obtained from the patient’s spouse, who was designated as the legal guardian following the patient’s death. She provided voluntary consent with full understanding that the patient’s data would be reported anonymously. Consent may be withdrawn prior to publication, but cannot be revoked thereafter.

STANDARDS OF REPORTING

CARE guidelines have been followed.

AVAILABILITY OF DATA AND MATERIALS

All data supporting this study are included within the article.

FUNDING

Declared none.

CONFLICT OF INTEREST

The authors declare no conflict of interest, financial or otherwise.

ACKNOWLEDGEMENTS

Substantive contributions for data collection were obtained from the bronchoscopy suite staff, who had already extracted image data from the computer-based system.

REFERENCES

[1] Sethu C, Sethu AU. Glomus tumour. Ann R Coll Surg Engl 2016; 98(1): e1-2. <http://dx.doi.org/10.1308/rcsann.2016.0005> PMID: 26688416

[2] Lee WQ, Li Y, Yeo NEM. Glomus tumour: An institutional experience of 31 cases. J Orthop Surg Res 2023; 18(1): 741. <http://dx.doi.org/10.1186/s13018-023-04234-1> PMID: 37777807



- [3] Kleontas A, Barbetakis N, Asteriou C, *et al.* Primary glomangiosarcoma of the lung: A case report. *J Cardiothorac Surg* 2010; 5(1): 76.  
<http://dx.doi.org/10.1186/1749-8090-5-76> PMID: 20920354
- [4] Gebauer F, Quaas A, Izicki JR, Vashist YK. Glomangioma of the lung: A case report and review of the literature. *J Med Case Reports* 2014; 8(1): 5.  
<http://dx.doi.org/10.1186/1752-1947-8-5> PMID: 24386948
- [5] Hamanaka R, Masuda R, Iwazaki M. Pulmonary glomus tumor observed for 6 years: A case report. *Respir Med Case Rep* 2021; 34: 101546.  
<http://dx.doi.org/10.1016/j.rmcr.2021.101546> PMID: 34820256
- [6] Yeom JA, Jeong YJ, Ahn HY, Eom JS, Lee CH, Hwang MH. Tracheal glomus tumor: A case report with CT imaging features. *Medicina* 2022; 58(6): 791.  
<http://dx.doi.org/10.3390/medicina58060791> PMID: 35744054
- [7] Wang H, Xie J, Tan Y, Jiang J. Glomus tumor of the trachea: A rare case report. *Int J Clin Exp Pathol* 2015; 8(8): 9723-6. PMID: 26464745
- [8] Reis-Filho JS, Carrilho C, Valenti C, *et al.* Is TTF1 a good immunohistochemical marker to distinguish primary from metastatic lung adenocarcinomas? *Pathol Res Pract* 2000; 196(12): 835-40.  
[http://dx.doi.org/10.1016/S0344-0338\(00\)80084-9](http://dx.doi.org/10.1016/S0344-0338(00)80084-9) PMID: 11156325
- [9] Tomita T. Significance of chromogranin A and synaptophysin in pancreatic neuroendocrine tumors. *Bosn J Basic Med Sci* 2020; 20(3): 336-46.  
<http://dx.doi.org/10.17305/bjbm.2020.4632> PMID: 32020844
- [10] Mravic M, LaChaud G, Nguyen A, Scott MA, Dry SM, James AW. Clinical and histopathological diagnosis of glomus tumor: An institutional experience of 138 cases. *Int J Surg Pathol* 2015; 23(3): 181-8.  
<http://dx.doi.org/10.1177/1066896914567330> PMID: 25614464
- [11] Dalfior D, Parisi A, Cannizzaro C, *et al.* Pulmonary glomus tumor. *Int J Surg Pathol* 2008; 16(1): 81-4.  
<http://dx.doi.org/10.1177/1066896907304520> PMID: 18203793
- [12] Zhang Y, Zhang QP, Ji YQ, Xu J. Bronchial glomus tumor with calcification: A case report. *World J Clin Cases* 2021; 9(14): 3320-6.  
<http://dx.doi.org/10.12998/wjcc.v9.i14.3320> PMID: 34002140
- [13] Tan Y, Yang P, Deng X, Tang Y. Glomangioma of the trachea: A case report and literature review. *Oncol Lett* 2015; 9(3): 1273-7.  
<http://dx.doi.org/10.3892/ol.2015.2871> PMID: 25663896
- [14] Lin F, Yang M, Pu Q, *et al.* Malignant glomus tumor in pleural cavity. *J Thorac Dis* 2015; 7(5): E126-30.  
<http://dx.doi.org/10.3978/j.issn.2072-1439.2015.04.50> PMID: 26101658
- [15] Oide T, Yasufuku K, Shibuya K, Yoshino I, Nakatani Y, Hiroshima K. Primary pulmonary glomus tumor of uncertain malignant potential: A case report with literature review focusing on current concepts of malignancy grade estimation. *Respir Med Case Rep* 2016; 19: 143-9.  
<http://dx.doi.org/10.1016/j.rmcr.2016.10.002> PMID: 27752464
- [16] Katabami M, Okamoto K, Ito K, Kimura K, Kaji H. Bronchogenic glomangiomyoma with local intravenous infiltration. *Eur Respir J* 2006; 28(5): 1060-4.  
<http://dx.doi.org/10.1183/09031936.00002106> PMID: 17074921
- [17] Hallak B, Yerly S, Bouayed S, Zidi L. Tracheal airway obstruction induced by a large glomangioma: discussion of management and literature review. *BMJ Case Rep* 2024; 17(9): e261481.  
<http://dx.doi.org/10.1136/bcr-2024-261481> PMID: 39343460
- [18] Acharya S, Anwar S, Thapa K, Thapa S, Lau M. Pulmonary glomus tumor. *Cureus* 2023; 15(5): e38684.  
<http://dx.doi.org/10.7759/cureus.38684> PMID: 37292573
- [19] Li Y, Wei J, Jiang J, *et al.* Evaluation of transbronchial lung cryobiopsy freezing time, biopsy size, histological quality, and incidence of complication: A prospective clinical trial. *Respiration* 2022; 101(3): 291-8.  
<http://dx.doi.org/10.1159/000519279> PMID: 34706367
- [20] Agarwal R, Dhooria S, Sehgal I, *et al.* Bronchoscopic lung cryobiopsy: An Indian association for bronchology position statement. *Lung India* 2019; 36(1): 48-59.  
[http://dx.doi.org/10.4103/lungindia.lungindia\\_75\\_18](http://dx.doi.org/10.4103/lungindia.lungindia_75_18) PMID: 30604705
- [21] Karcioglu O, Selçuk ZT. Management of iatrogenic airway bleeding with flexible bronchoscopy: Evidence or experience-based? *Tuberk Toraks* 2023; 71(4): 400-7.  
<http://dx.doi.org/10.5578/tt.20239608> PMID: 38152010
- [22] Orellana-Barrios M, Yepes-Hurtado A, Huizar I. Use of a dual lumen endobronchial tube with a bronchial blocker to treat massive hemoptysis. *Chest* 2014; 146(4): 779A.  
<http://dx.doi.org/10.1378/chest.1995186>
- [23] Folpe AL. Glomus tumours. World Health Organization - Pathology and Genetics of Tumours of Soft Tissue and Bone. Lyon, France: IARC 2002; pp. 136-7.
- [24] Sbaraglia M, Bellan E, Dei Tos AP. The 2020 WHO classification of soft tissue tumours: News and perspectives. *Pathologica* 2020; 113(2): 70-84.  
<http://dx.doi.org/10.32074/1591-951X-213> PMID: 33179614
- [25] Baena-Del Valle JA, Murillo-Echeverri VE, Gaviria-Velásquez A, Celis-Mejía DM, Matute-Turizo G. Glomus tumour of the lung: A case report and literature review. *Cirugía y Cirujanos* 2015; 83(4): 319-23.  
<http://dx.doi.org/10.1016/j.circen.2015.09.007> PMID: 26183025
- [26] Wan PZ, Han Q, Wang EH, Lin XY. Glomus tumor of uncertain malignant potential of the lung: A case report and review of literature. *Int J Clin Exp Pathol* 2015; 8(11): 15402-6. PMID: 26823902
- [27] Lin J, Shen J, Yue H, Li Q, Cheng Y, Zhou M. Gastric glomus tumor: A clinicopathologic and immunohistochemical study of 21 cases. *BioMed Res Int* 2020; 2020(1): 5637893.  
<http://dx.doi.org/10.1155/2020/5637893> PMID: 32337257
- [28] Perțea M, Poroch V, Velenciuc N, *et al.* Clinical, histopathological and immunohistochemical features of glomus tumor of the nail bed. *Rom J Morphol Embryol* 2021; 62(1): 233-8.  
<http://dx.doi.org/10.47162/RJME.62.1.23> PMID: 34609426
- [29] Prero MY, Gener M, Taboada EM, Oermann CM. Endobronchial glomus tumor in a child. *Pediatr Allergy Immunol Pulmonol* 2019; 32(4): 163-6.  
<http://dx.doi.org/10.1089/ped.2019.1065> PMID: 32140287
- [30] Erinc A, Satıcı C, Ozdemir C. Endobronchial glomus tumor. *Arch Bronconeumol* 2023; 59(7): 443-4.  
<http://dx.doi.org/10.1016/j.arbres.2023.03.019> PMID: 37045726
- [31] Rashid Ali MRS, Kannan KKS. Endobronchial glomus tumor. *J Bronchology Interv Pulmonol* 2015; 22(1): 66-8.  
<http://dx.doi.org/10.1097/LBR.0000000000000128> PMID: 25590487
- [32] Ho RL, Jeong BH, Han J, Kim H. Therapeutic rigid bronchoscopy for endobronchial glomus tumors: A case series. *BMC Pulm Med* 2025; 25(1): 39.  
<http://dx.doi.org/10.1186/s12890-024-03466-z> PMID: 39856645
- [33] Tanaka K, Nakajima T, Inage T, Sakairi Y, Suzuki H, Yoshino I. Clinical experience of transbronchoscopic laser ablation for central airway stenosis using a high-power diode laser—ten years' experience at a single institute. *Ann Palliat Med* 2022; 11(5): 1644-8.  
<http://dx.doi.org/10.21037/apm-21-2273> PMID: 35016516
- [34] Zhou YM, Song N, Lin L, Jiang GN, Jiang S. Application of preoperative embolization during surgery for the destroyed lung. *Ann Palliat Med* 2020; 9(3): 644-7.  
<http://dx.doi.org/10.21037/apm.2020.04.02> PMID: 32312066
- [35] Haraguchi S, Yamamoto M, Nishimura H. A glomus tumor of the trachea—A case report. *Nihon Kyobu Geka Gakkai Zasshi* 1991; 39(2): 214-8. PMID: 1851796
- [36] Shin DH, Park SS, Lee JH, Park MH, Lee JD. Oncocytic glomus tumor of the trachea. *Chest* 1990; 98(4): 1021-3.  
<http://dx.doi.org/10.1378/chest.98.4.1021> PMID: 2170078
- [37] García-Prats MD, Sotelo-Rodríguez MT, Ballestín C, *et al.* Glomus

- tumour of the trachea: Report of a case with microscopic, ultrastructural and immunohistochemical examination and review of the literature. *Histopathology* 1991; 19(5): 459-64.  
<http://dx.doi.org/10.1111/j.1365-2559.1991.tb00237.x> PMID: 1661702
- [38] Arapantoni-Dadioti P, Panayiotides J, Fatsis M, Antypas G. Tracheal glomus tumour. *Respiration* 1995; 62(3): 160-2.  
<http://dx.doi.org/10.1159/000196414> PMID: 7569339
- [39] Koskinen SK, Niemi PT, Ekfors TO, Sipilä J, Valavaara R, Dean PB. Glomus tumor of the trachea. *Eur Radiol* 1998; 8(3): 364-6.  
<http://dx.doi.org/10.1007/s003300050395> PMID: 9510566
- [40] Watanabe M, Takagi K, Ono K, *et al.* Successful resection of a glomus tumor arising from the lower trachea: Report of a case. *Surg Today* 1998; 28(3): 332-4.  
<http://dx.doi.org/10.1007/s005950050134> PMID: 9548322
- [41] Menaissy YM, Gal AA, Mansour KA. Glomus tumor of the trachea. *Ann Thorac Surg* 2000; 70(1): 295-7.  
[http://dx.doi.org/10.1016/S0003-4975\(00\)01285-6](http://dx.doi.org/10.1016/S0003-4975(00)01285-6) PMID: 10921732
- [42] Gowan RT, Shamji FM, Perkins DG, Maziak DE. Glomus tumor of the trachea. *Ann Thorac Surg* 2001; 72(2): 598-600.  
[http://dx.doi.org/10.1016/S0003-4975\(00\)02278-5](http://dx.doi.org/10.1016/S0003-4975(00)02278-5) PMID: 11515904
- [43] Chien ST, Lee TM, Hsu JY, Wang JS, Tseng HH. Glomus tumor of the trachea. *J Chin Med Assoc* 2003; 66(9): 551-4.  
 PMID: 14649680
- [44] Nadrous HF, Allen MS, Bartholmai BJ, Aughenbaugh GL, Lewis JT, Jett JR. Glomus tumor of the trachea: Value of multidetector computed tomographic virtual bronchoscopy. *Mayo Clin Proc* 2004; 79(2): 237-40.  
<http://dx.doi.org/10.4065/79.2.237> PMID: 14959919
- [45] Haver KE, Hartnick CJ, Ryan DP, Shailam R, Mark EJ. Case 10-2008. *N Engl J Med* 2008; 358(13): 1382-90.  
<http://dx.doi.org/10.1056/NEJMcp0800629> PMID: 18367742
- [46] Colaut F, Toniolo L, Scapinello A, Pozzobon M. Tracheal glomus tumor successfully resected with rigid bronchoscopy: A case report. *J Thorac Oncol* 2008; 3(9): 1065-7.  
<http://dx.doi.org/10.1097/JTO.0b013e318183af45> PMID: 18758313
- [47] Parker KL, Zervos MD, Donington JS, Shukla PS, Bizakis CS. Tracheal glomangioma in a patient with asthma and chest pain. *J Clin Oncol* 2010; 28(2): e9-e10.  
<http://dx.doi.org/10.1200/JCO.2009.22.7942> PMID: 19858390
- [48] Shang Y, Huang Y, Huang H, *et al.* Removal of glomus tumor in the lower tracheal segment with a flexible bronchoscope: Report of two cases. *Intern Med* 2010; 49(9): 865-9.  
<http://dx.doi.org/10.2169/internalmedicine.49.3013> PMID: 20453410
- [49] Fukumitsu K, Ning Y, Kanemitsu Y, *et al.* Tracheal glomus tumor complicated with asthma exacerbation in a pregnant woman. *Intern Med* 2023; 62(14): 2123-8.  
<http://dx.doi.org/10.2169/internalmedicine.0510-22> PMID: 36450466

**DISCLAIMER:** The above article has been published, as is, ahead-of-print, to provide early visibility but is not the final version. Major publication processes like copyediting, proofing, typesetting and further review are still to be done and may lead to changes in the final published version, if it is eventually published. All legal disclaimers that apply to the final published article also apply to this ahead-of-print version.